## Cells of seminiferous tubule

epithelial cell spermatogonium spermatid

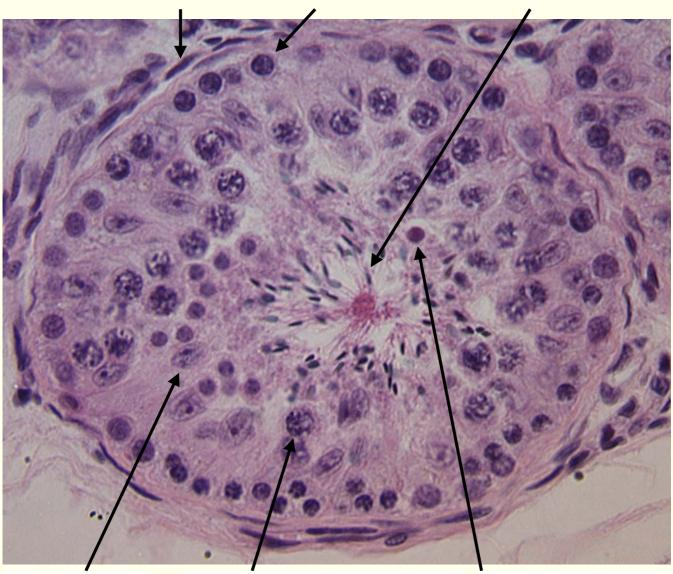

Sertoli cell

primary spermatocyte in meiotic prophase

secondary spermatocyte

Courtesy: J Sanderson

